

FALLVORSTELLUNG BIDIRECTIONAL ACCESS & MULTIPLE TOOLS

MANAGEMENT AND TOOLBOX

REXHA, ENIDA

AK. ST. GEORG, HAMBURG

E.REXHA@ASKLEPIOS.COM

TLE COMMUNITY & FRIENDS

The future belongs to those who prepare for it today!

WISSENSCHAFTLICHE LEITUNG:

PD Dr. med. Samer Hakmi, Asklepios Klinik St. Georg
Crowne Plaza City Alster, Graumannsweg 10, 22087 Hamburg

PATIENT HISTORY

- 40-jährige Patientin Z.n. linkseitiger DDD-PM-Implantation (Medtronic Ensura DR) 2013
- bei Z.n. Synkope und Nachweis von AV-Block II Typ Mobitz I im EKG
- Z.n. symptomatischer Thrombose der linken V. subclavia mit Armschwellung und Parästhesien 2017 (Z.n. Therapie mit Apixaban)
- Aktuell: Zuweisung zur Evaluation einer Systemextraktion bei ERI, Reizschwellenanstieg der RV-Sonde und Patientenwunsch (AP-/VP-Anteil 0.1%).
- Erstvorstellung 09/2023, Folgetermin 10/2023, telefonischer Termin 12/2023



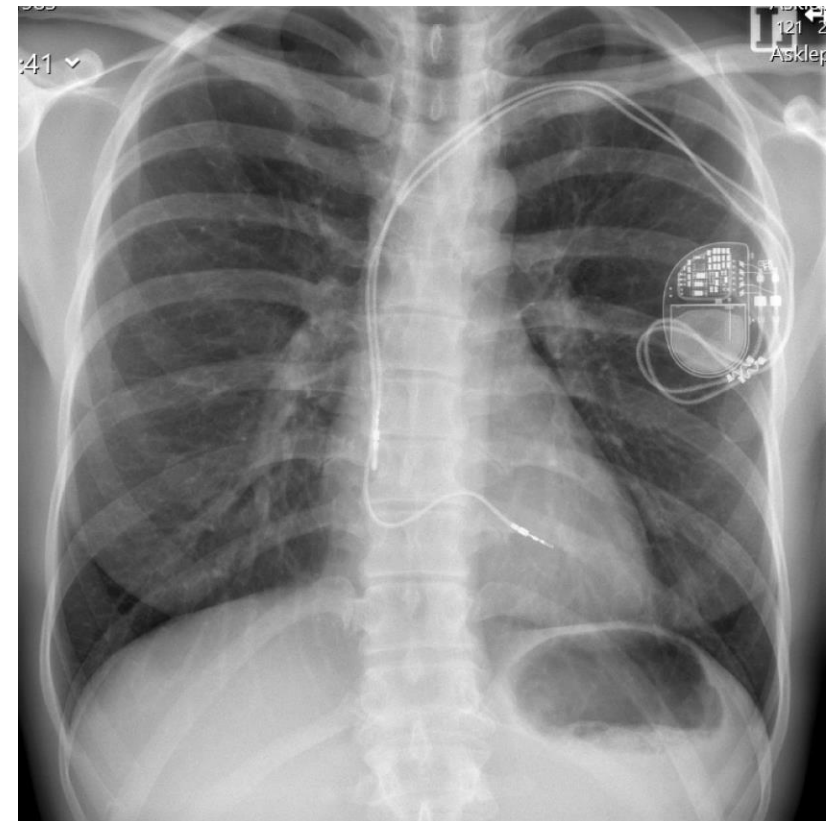

DIAGNOSTICS



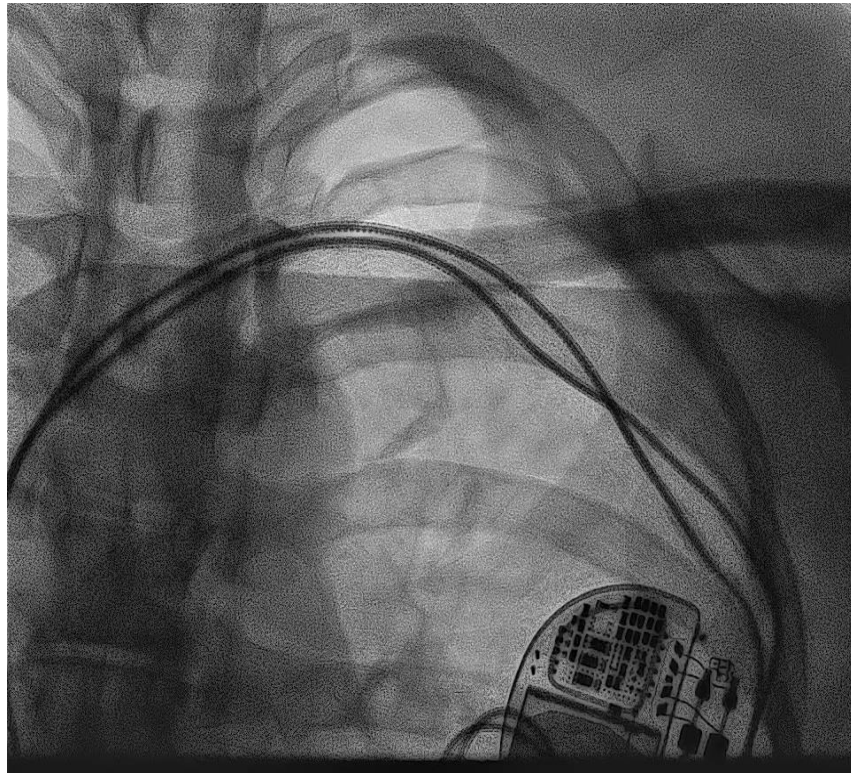

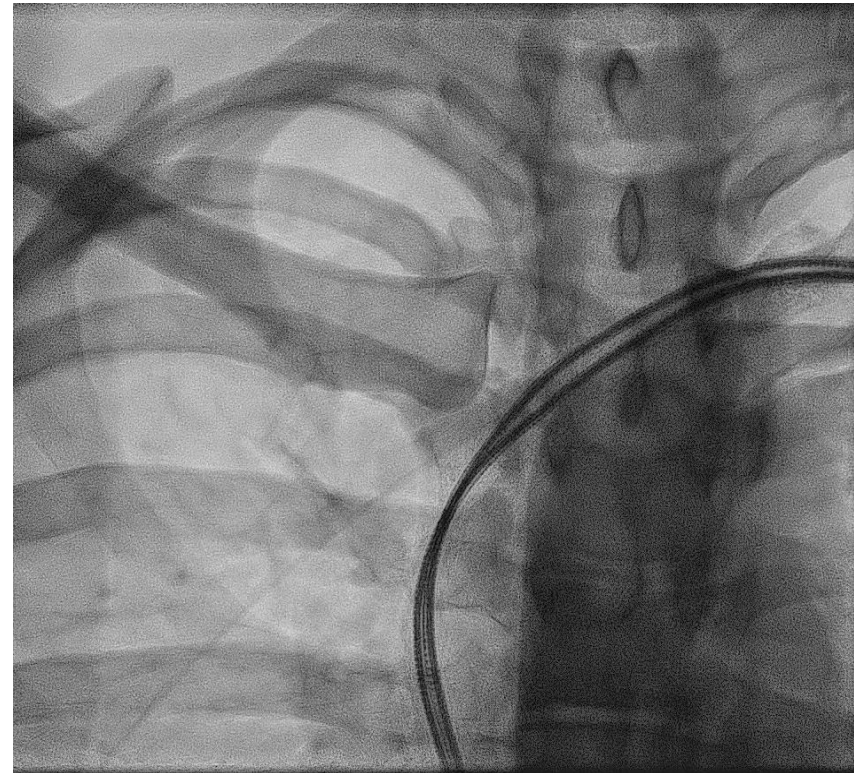

DIAGNOSTICS



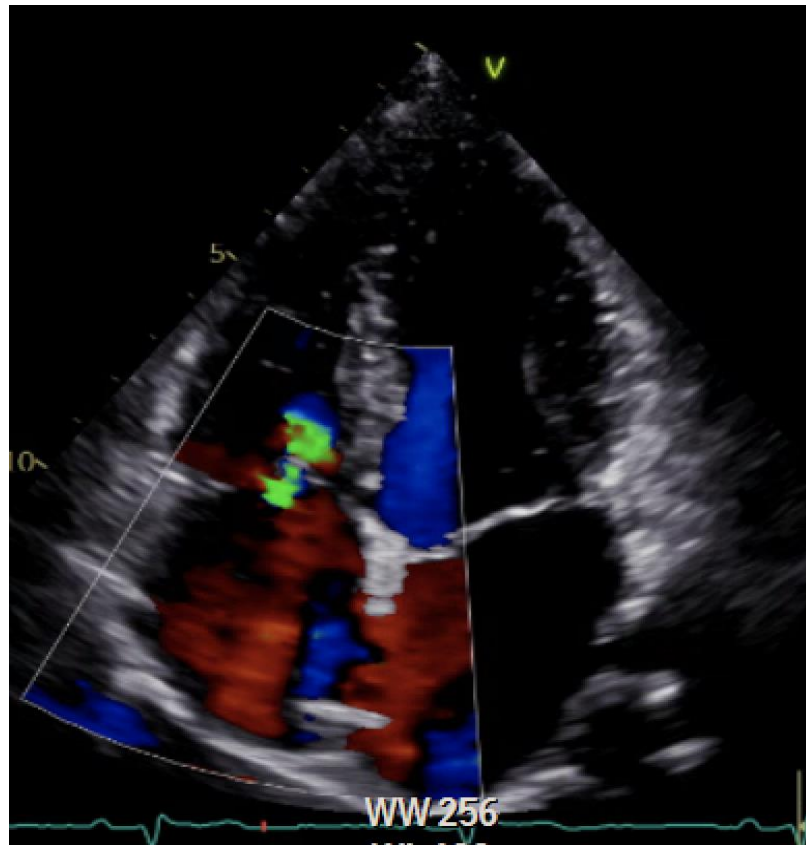

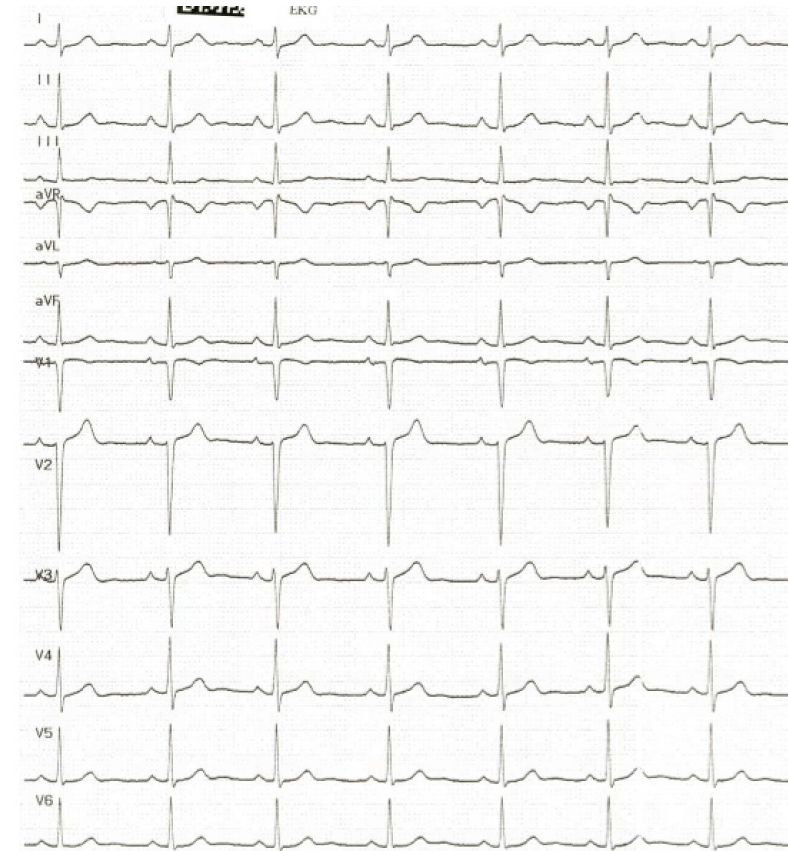

INDICATION

PATIENTENWUNSCH

PREPARATION

10. ANWENDERTREFFEN HAMBURG
13./14.09.2024

ENIDA REXHA, AK. ST. GEORG, HAMBURG



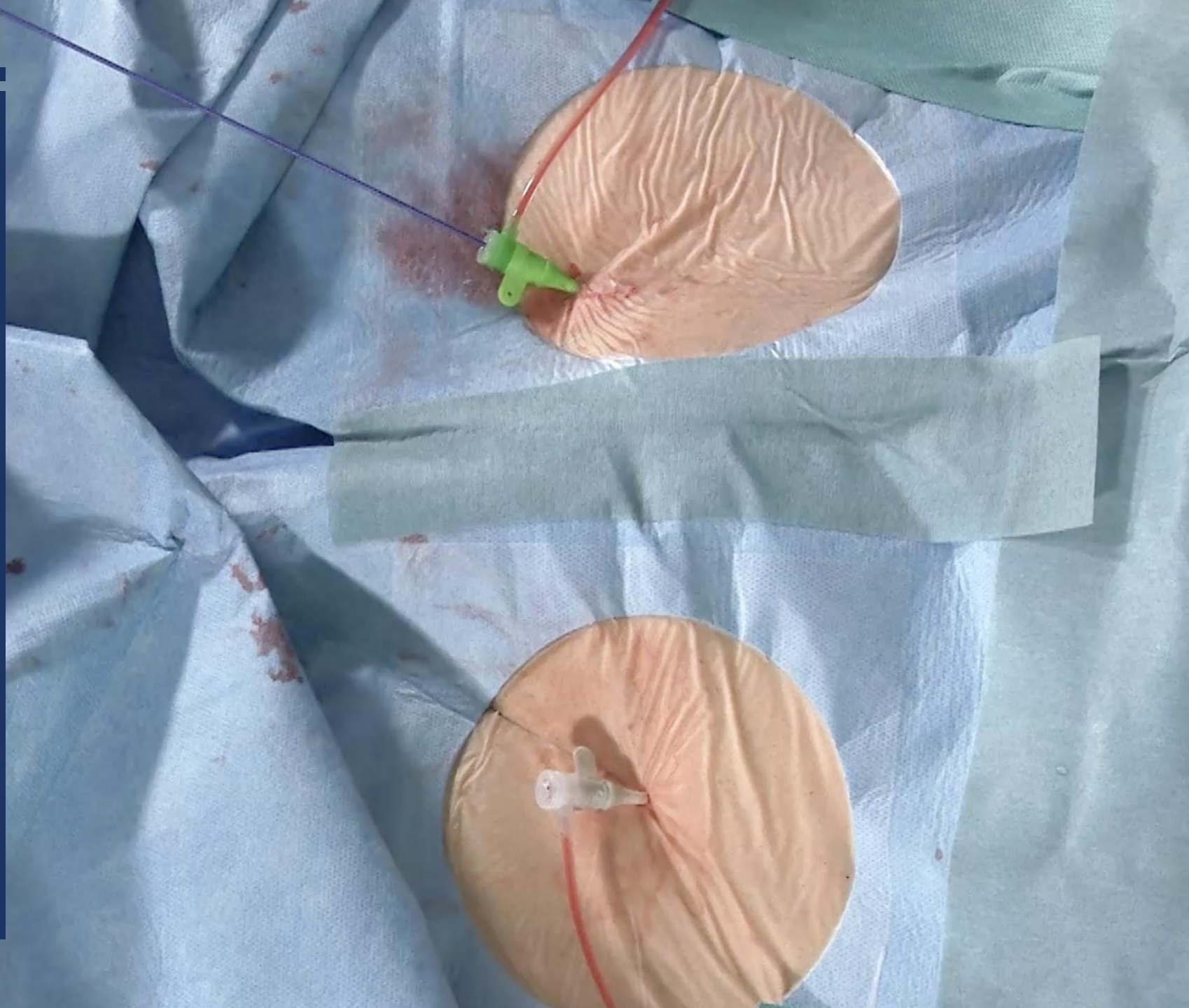

MANAGEMENT



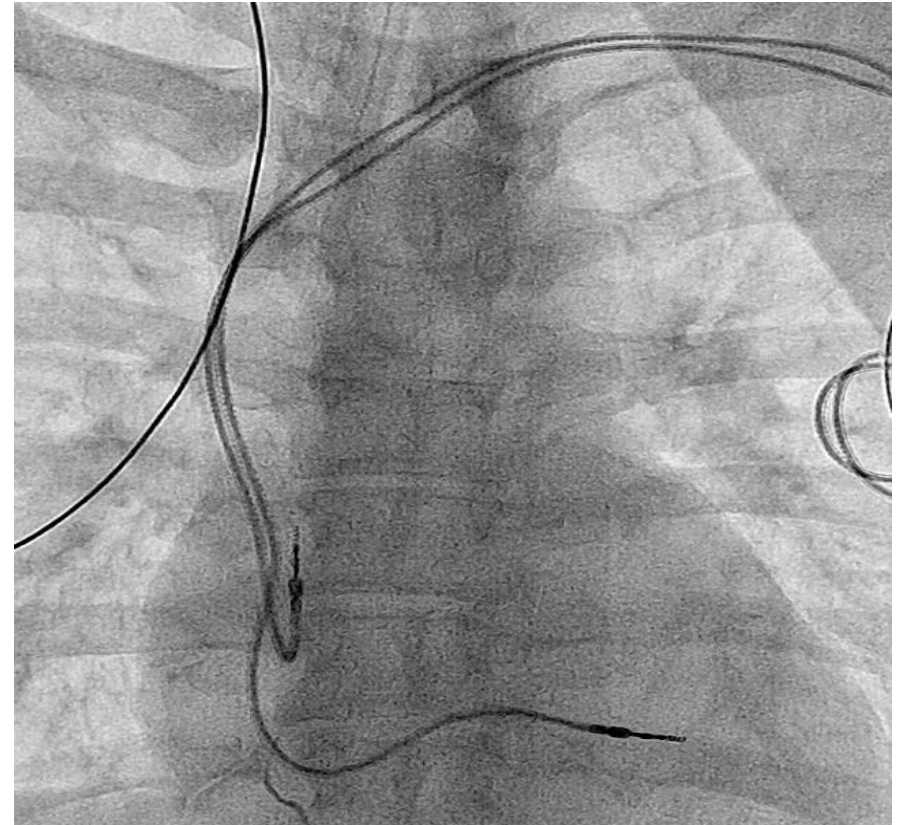

MANAGEMENT



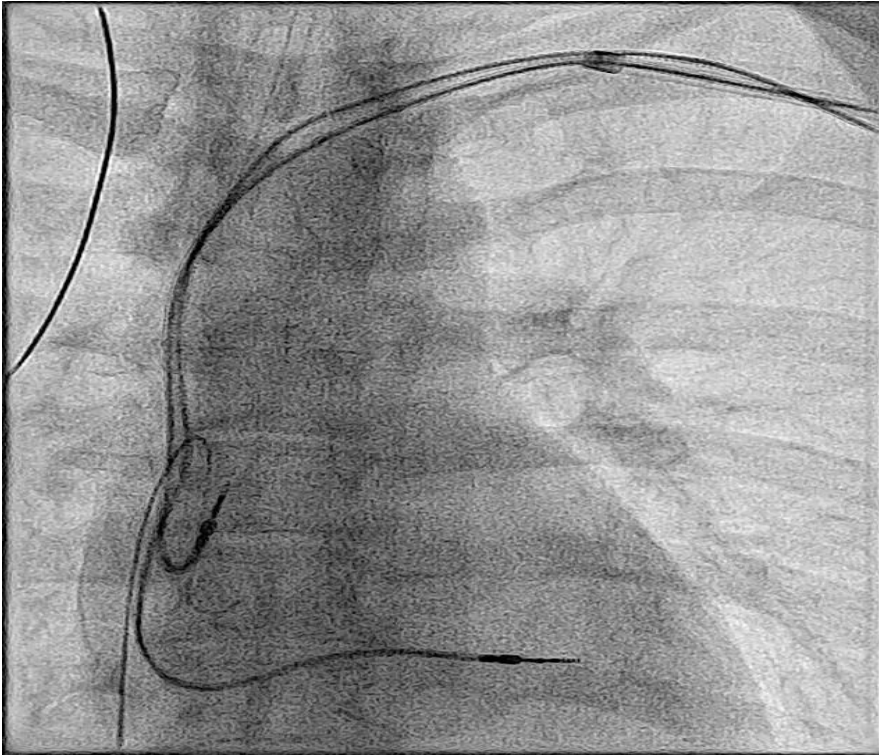

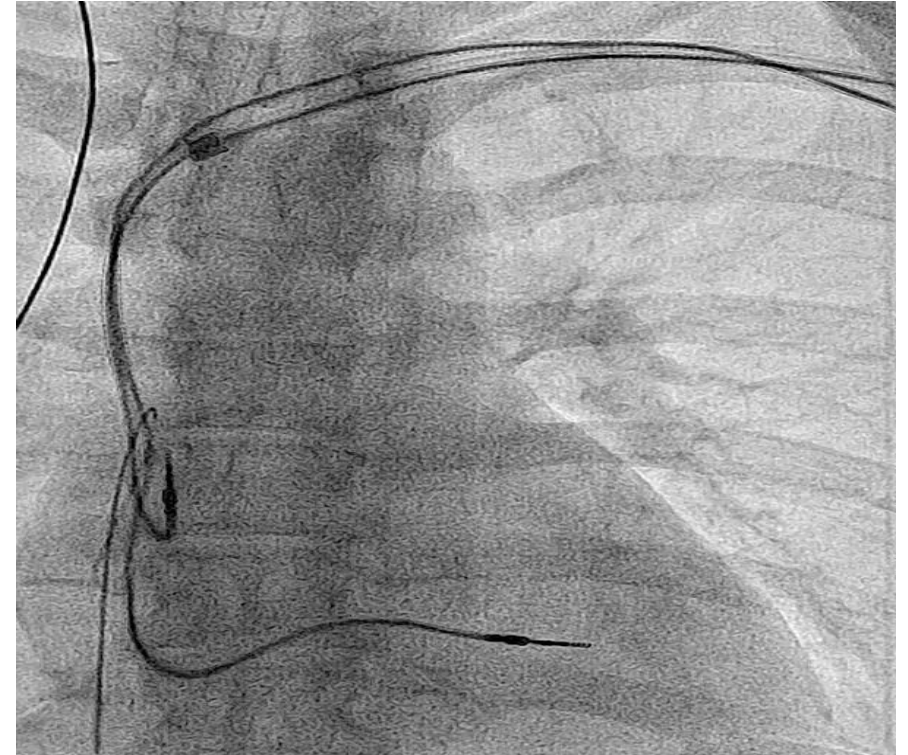

MANAGEMENT



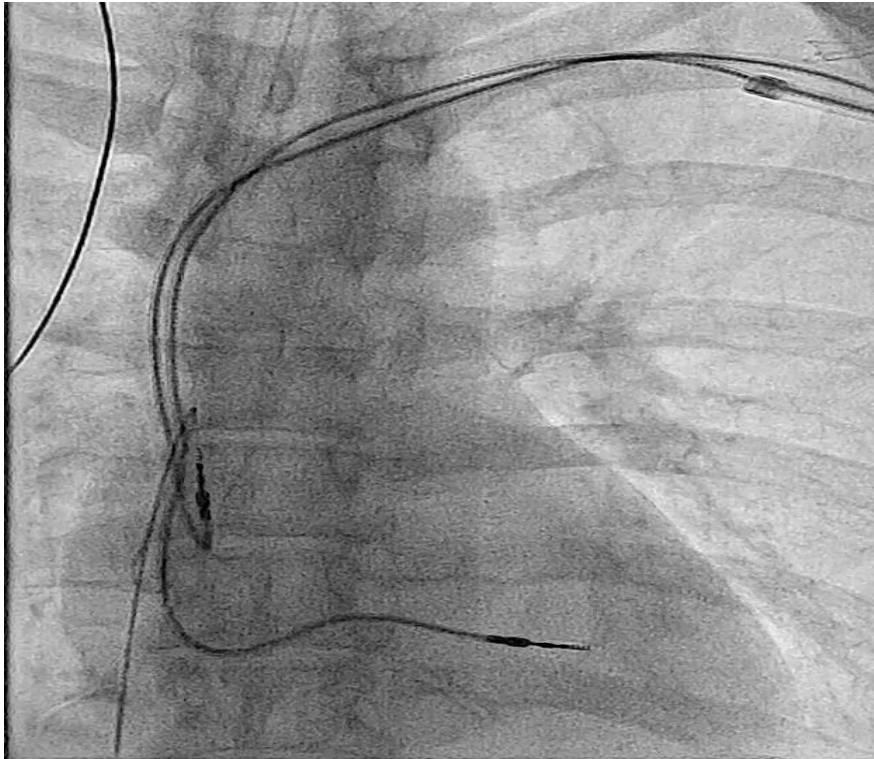

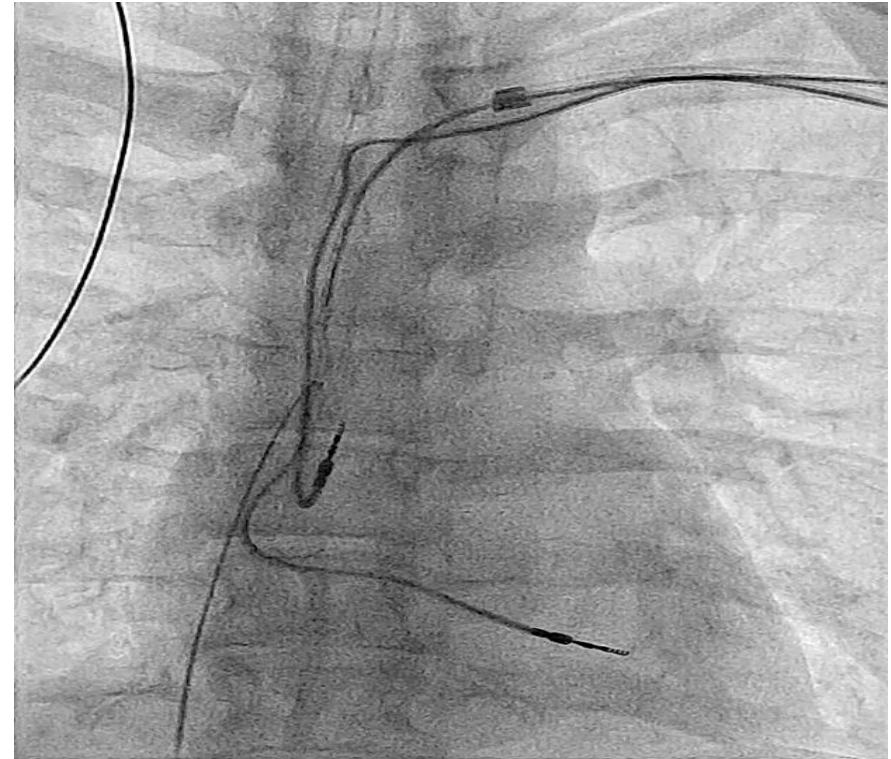

MANAGEMENT



MANAGEMENT



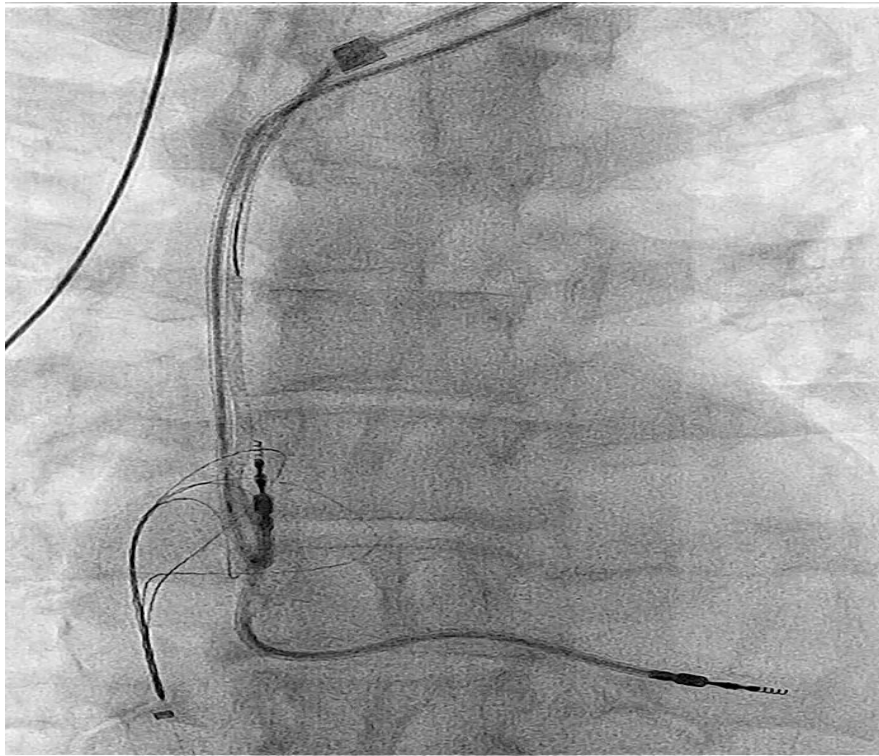

EN snare

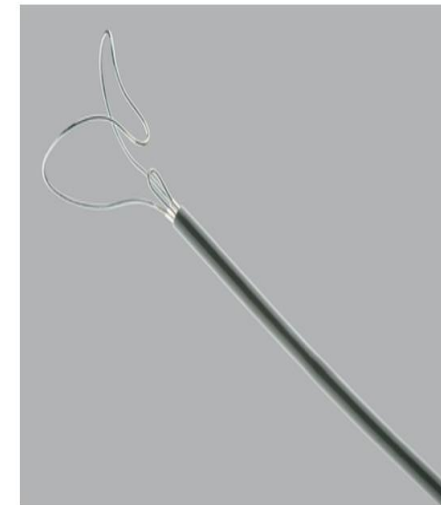

Needle's eye snare

One snare



MANAGEMENT



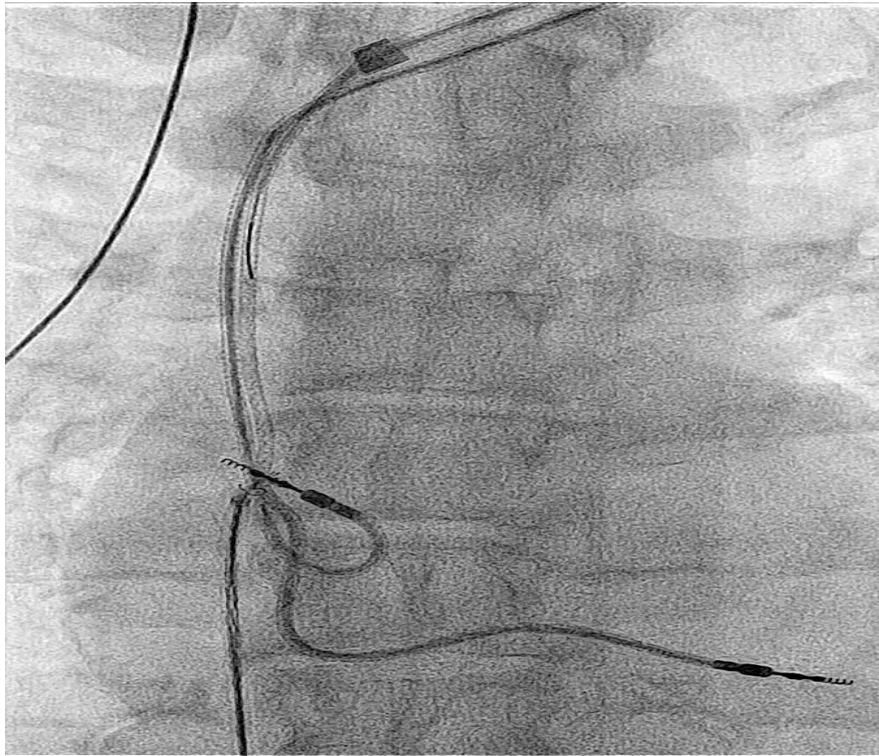

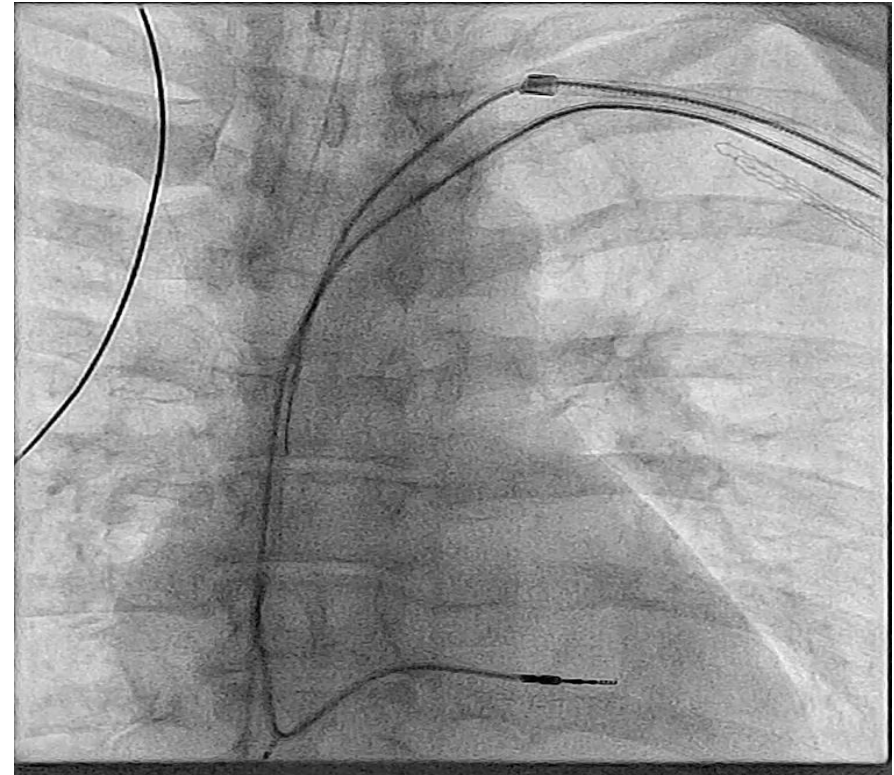

MANAGEMENT



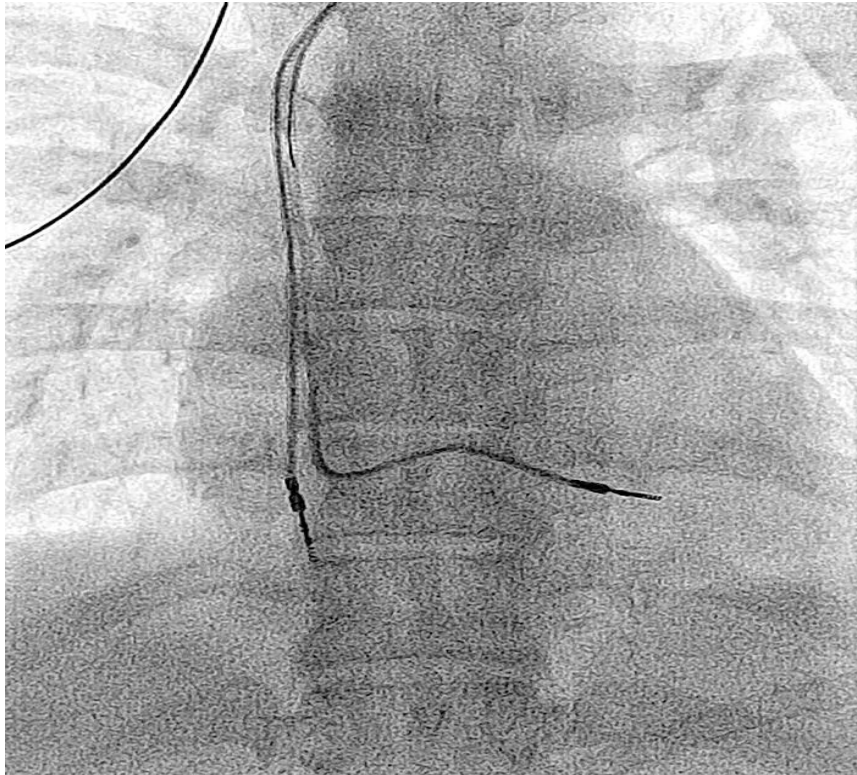

MANAGEMENT



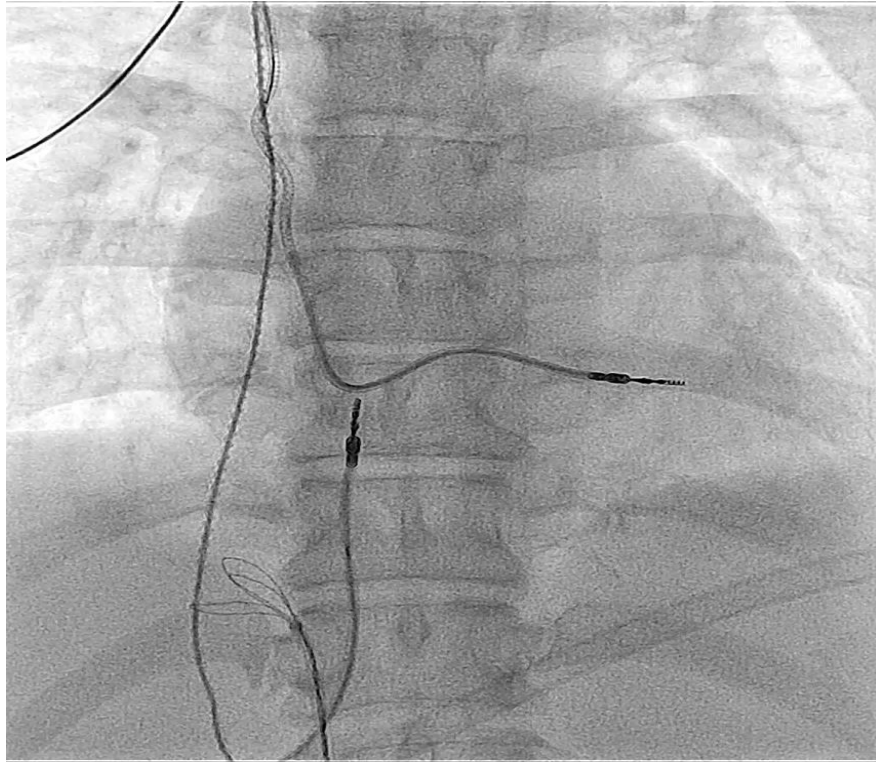

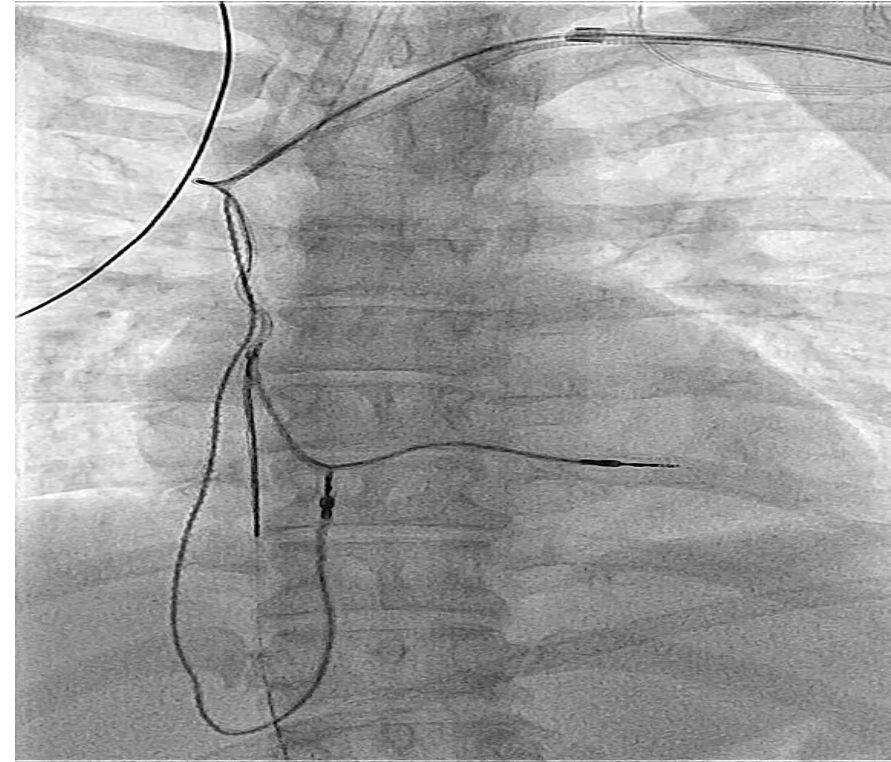

MANAGEMENT

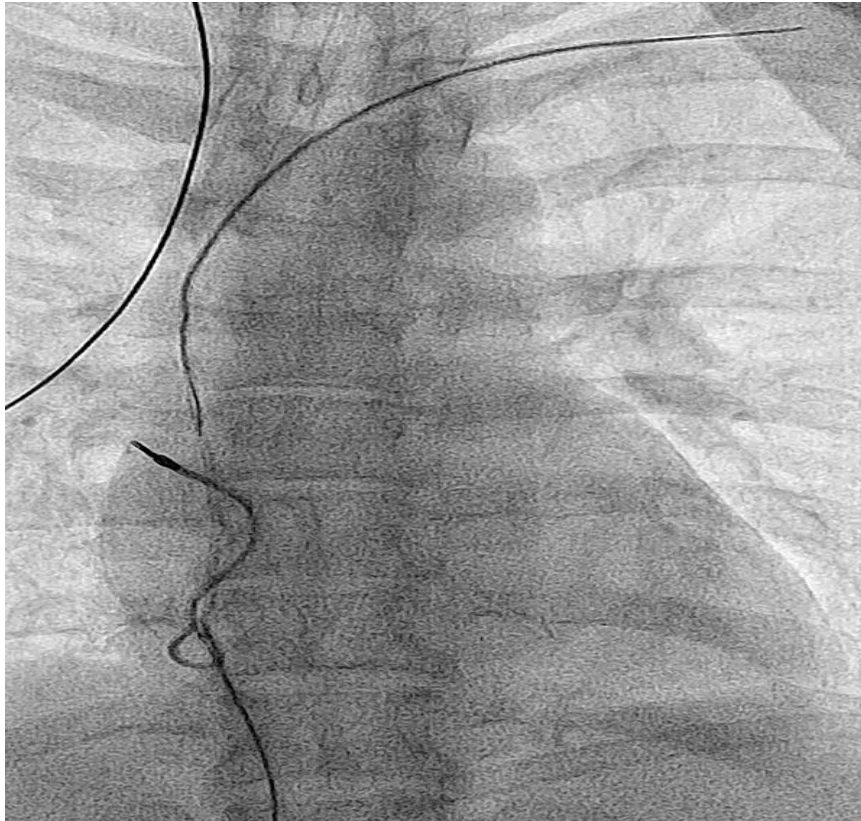

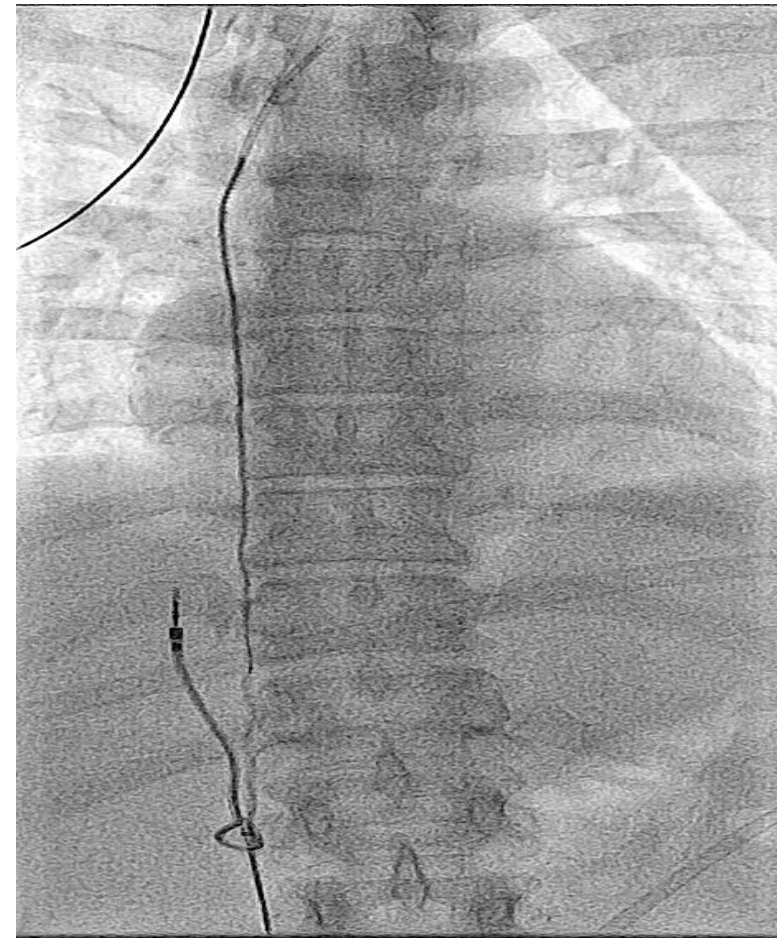

MANAGEMENT



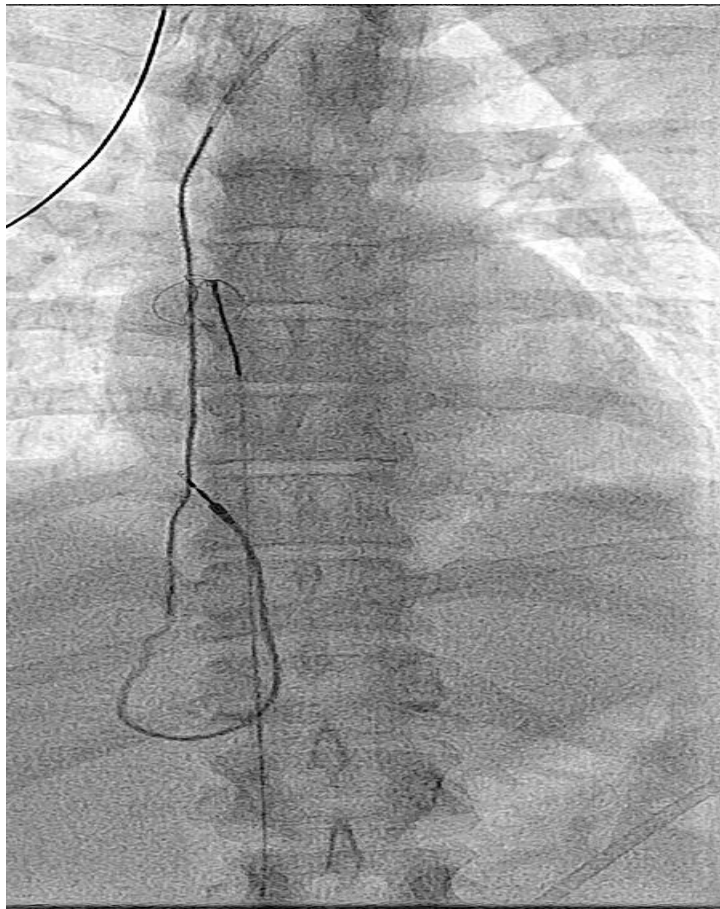

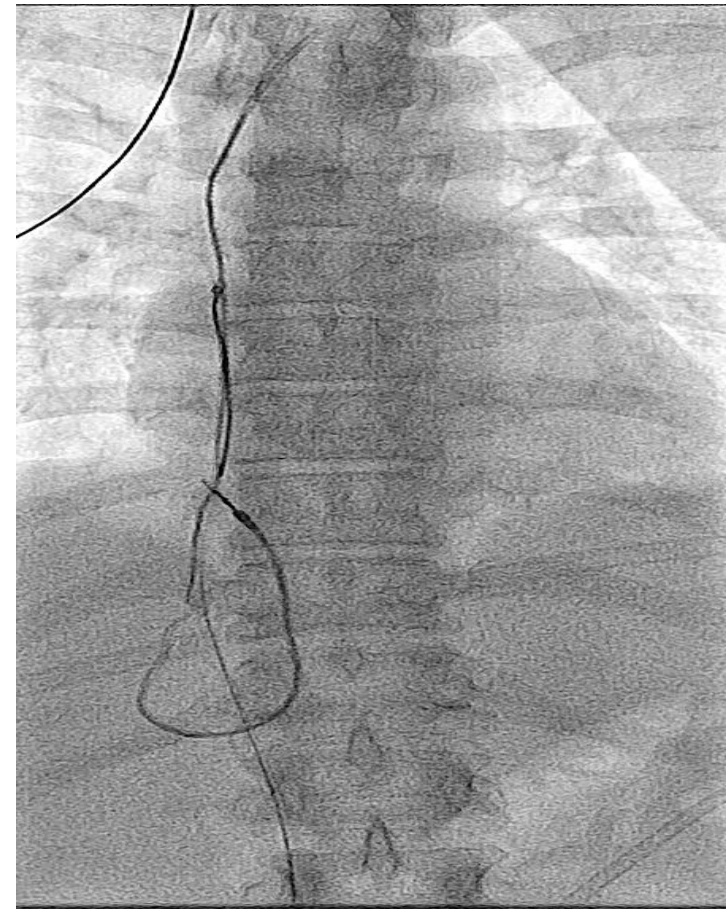

MANAGEMENT





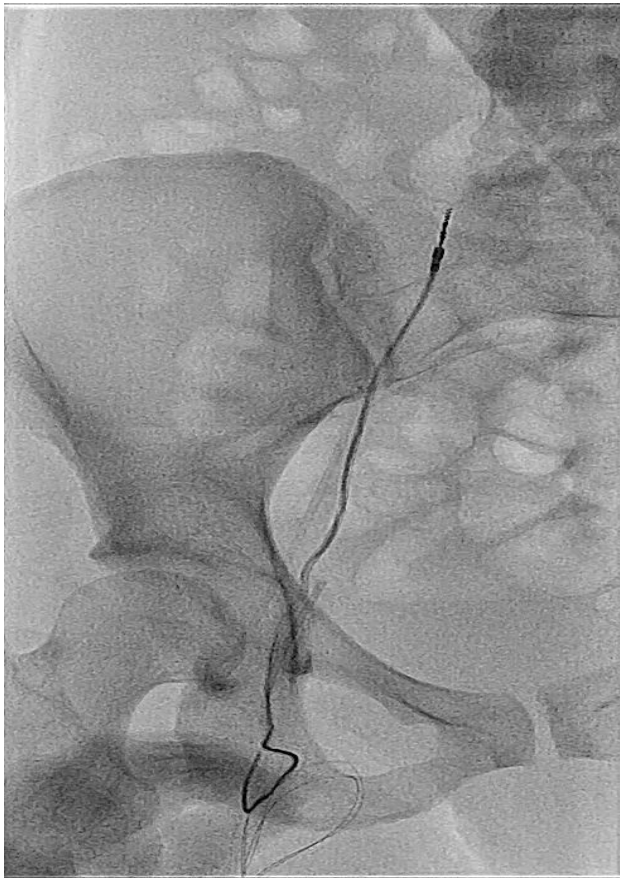

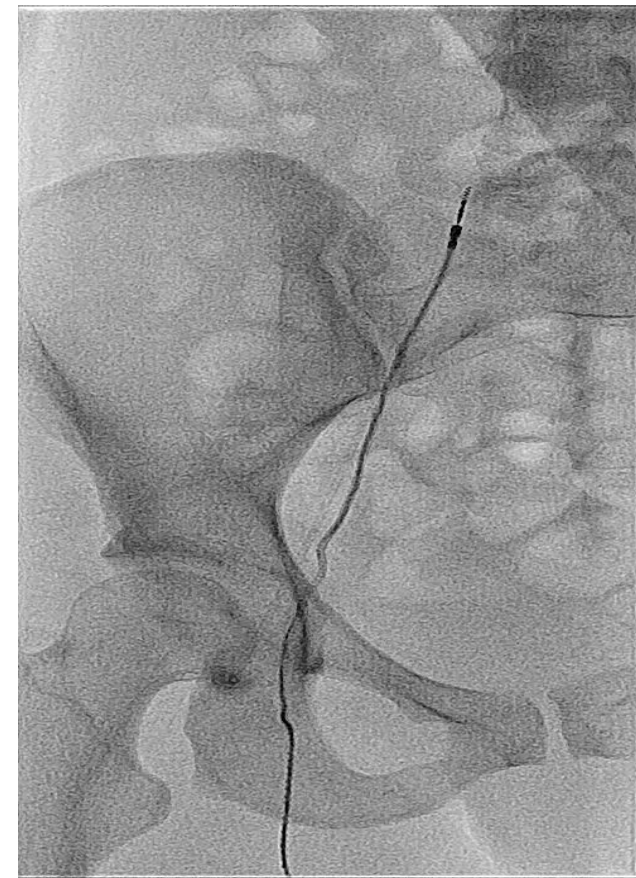

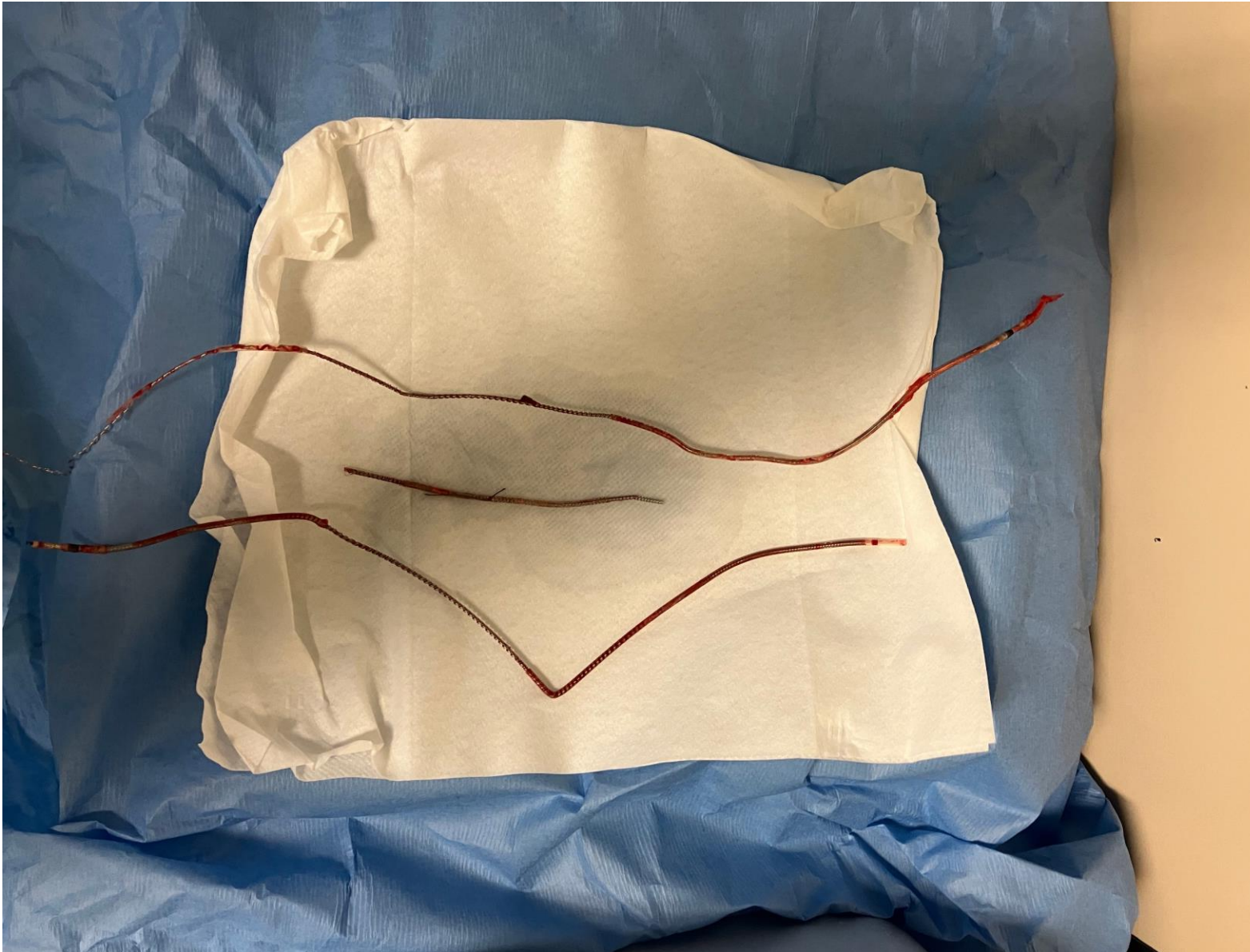

OUTCOME

10. ANWENDERTREFFEN
HAMBURG 13./14.09.2024



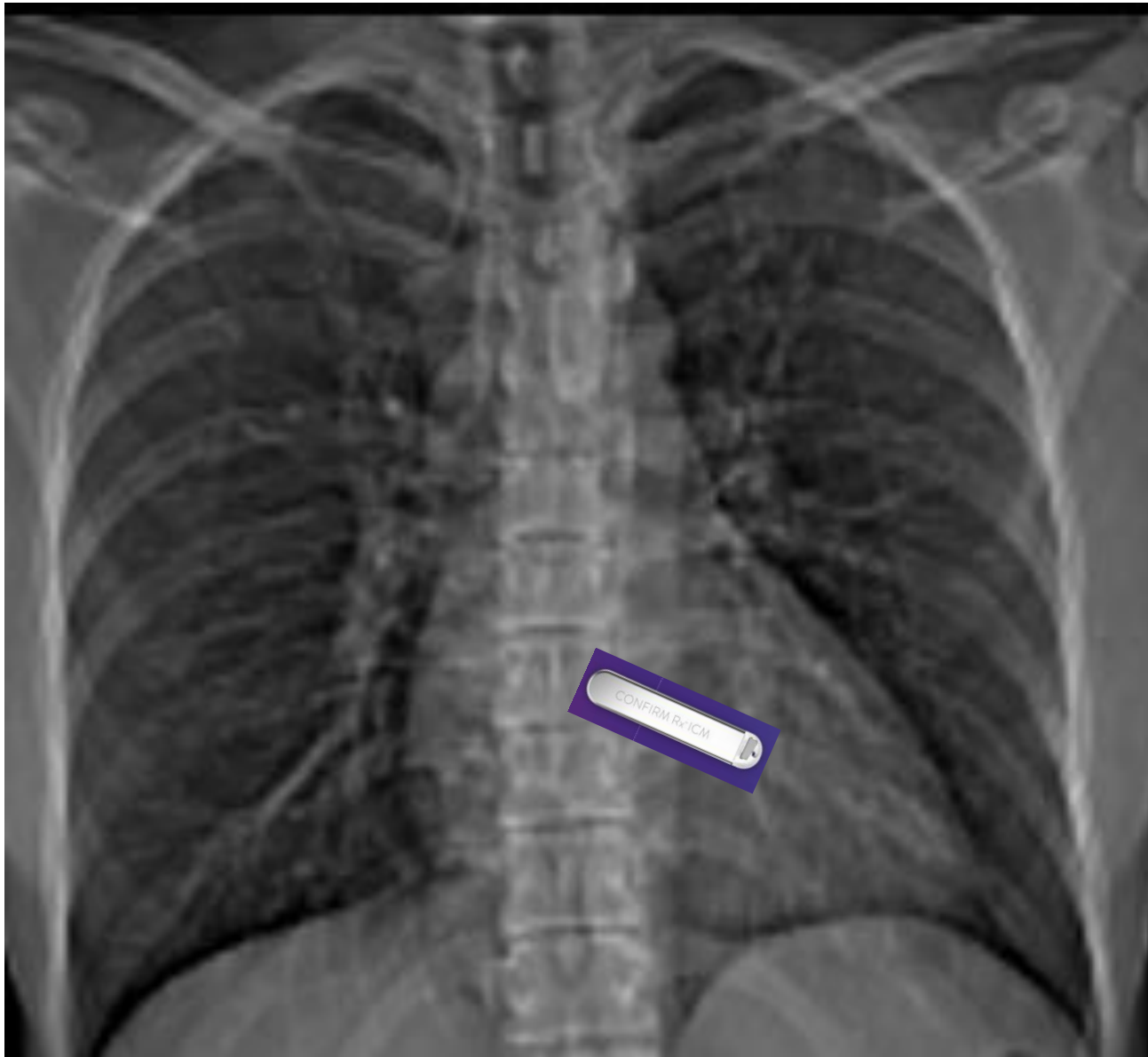

OUTCOME

10. ANWENDERTREFFEN HAMBURG
13./14.09.2024

TAKE-HOME MESSAGE

Für eine erfolgreiche Sondenextraktion brauchen wir:

- Multiple Tools (Laser-/Mechanische Sheaths, Snare, unterschiedliche Drähte)
- Wechsel zwischen den Tools und Sonden, u.a. mit Aufrüstung auf ein größeres Lumen
- Technik
- Erfahrung
- Bidirektionalen Zugang

DANKE FÜR DIE AUFMERKSAMKEIT



EN snare



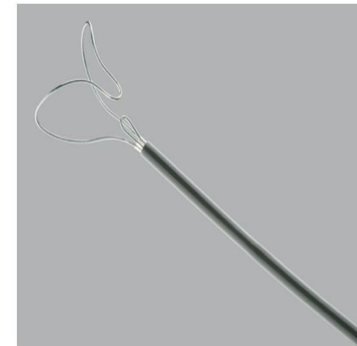

One snare



Needle's eye snare

