PHILIPS

Ultrasound

Affiniti

Understanding your everyday in MSK

Rheumatologist Dr Dehaine uses Philips Affiniti in his private practice in Paris.

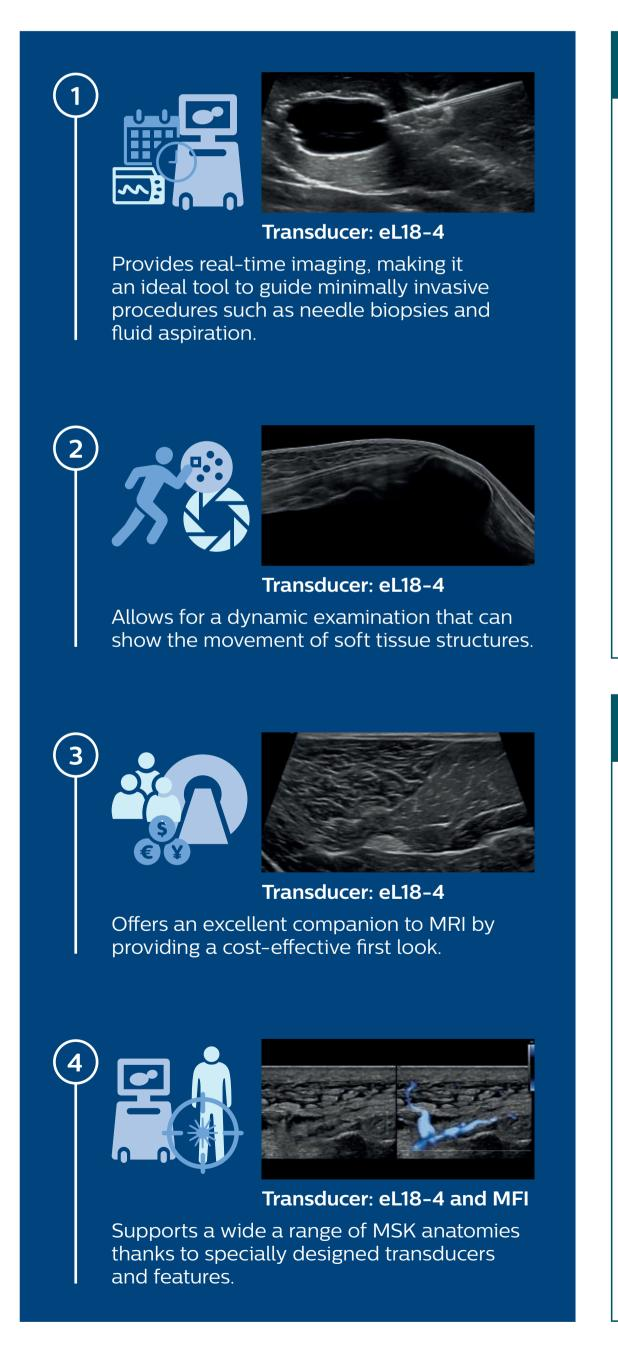

Patient: Male, 37 years

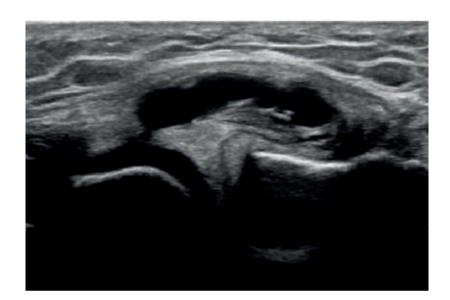

US exam: Transducer:

Lateral meniscal cyst with a horizontal fissure L18-5 Treatment: US-guided needle aspiration followed by a corticoid injection

Patient: Female, 37 years

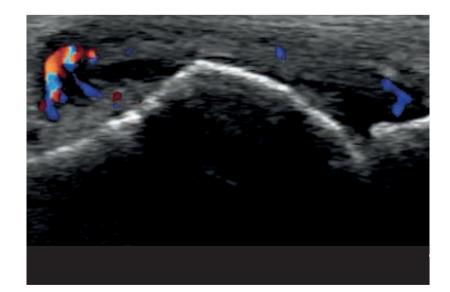

US exam: Transducer: Diagnosis: Treatment:

L18-5 Left MTP-1 Arthritis **US-guided injection**

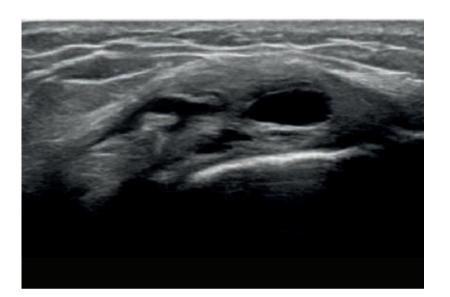

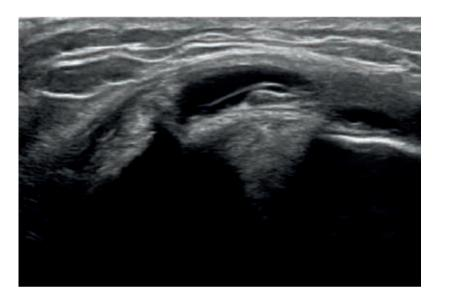

Transducer: L18-5

Patient: Female, 30 years

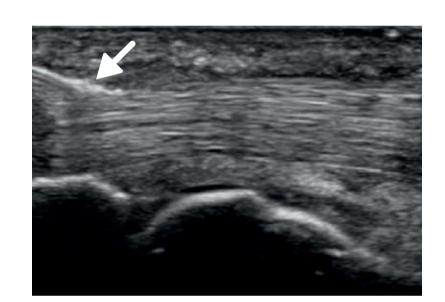

US exam:

Transducer: Diagnosis: **Treatment**:

L15-7io

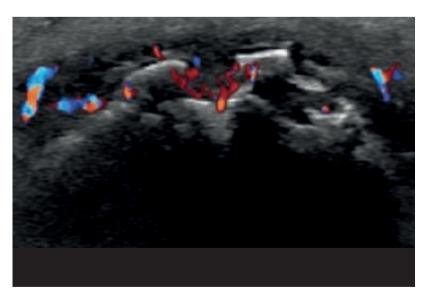



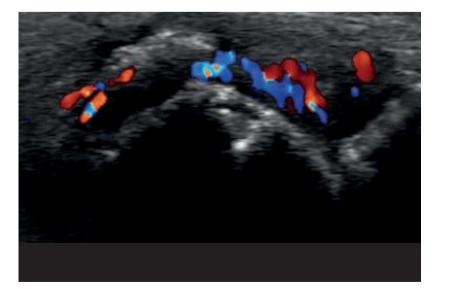

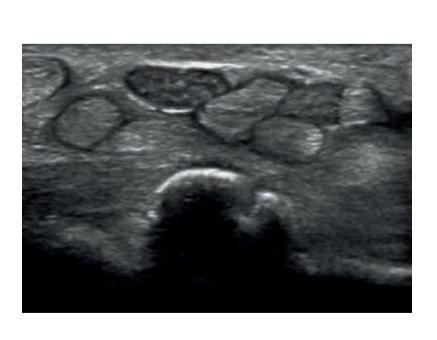

US exam: Transducer: Diagnosis: **Treatment**:

L18-5

Transducer: L18-5

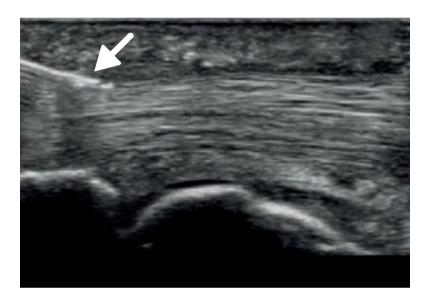

Thicker retinaculum of the thumb extensor tendon that causes pain on the outer side of the wrist

De Quervain's Tenosynovitis, type 2 US-guided injection to target the sheath of the short thumb extensor

Transducer: L15-7io

Patient: Female, 75 years

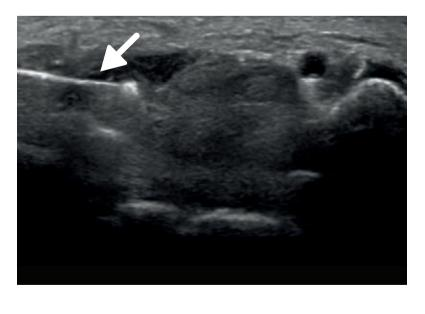

Paresthesia in three fingers

Carpal tunnel syndrome **US-guided injection**



© 2017 Koninklijke Philips N.V. All rights reserved. Specifications are subject to change without notice.

www.philips.com/ultrasound 4522 991 31991 * DEC 2017