# Introduction to transthoracic echo – POC views

## Parasternal long-axis



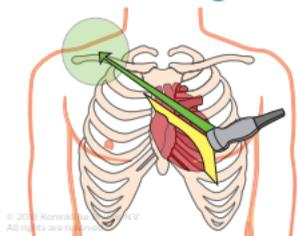

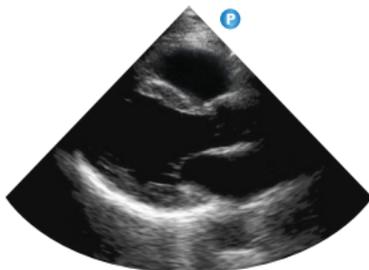

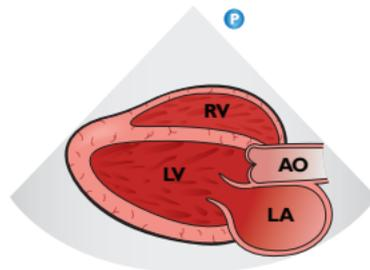

## Parasternal short-axis LV



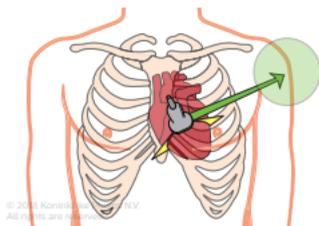

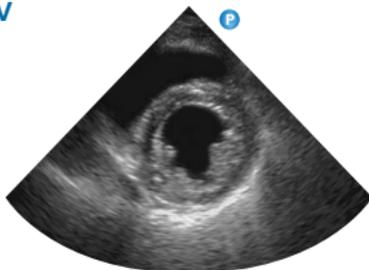

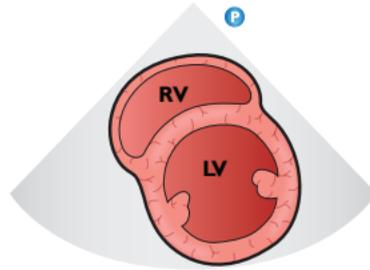

## Apical four-chamber



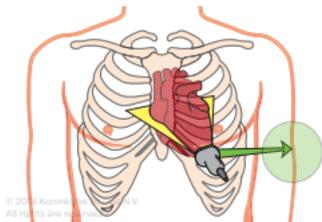

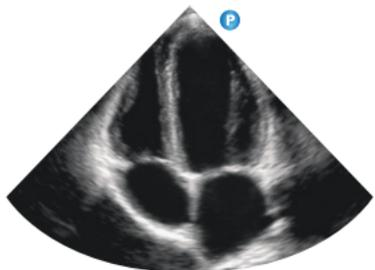

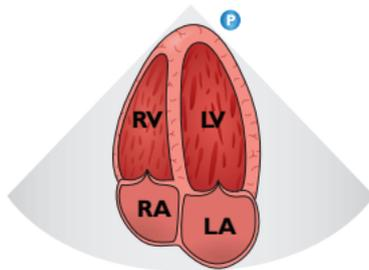

To view the complete  
"Introduction to  
transthoracic echo"  
tutorial visit:

[www.philips.com/  
CCEMedication](http://www.philips.com/CCEMedication)

## Subcostal four-chamber



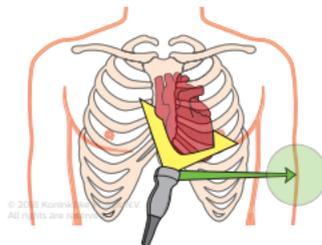

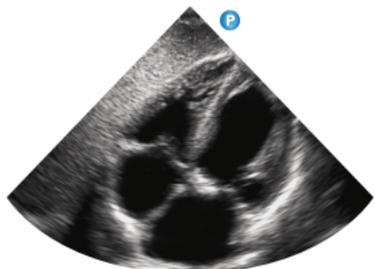

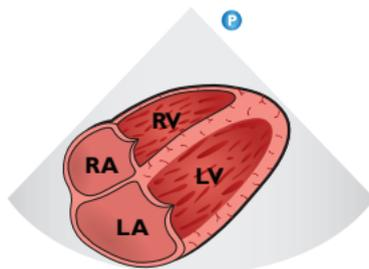

## Subcostal inferior vena cava



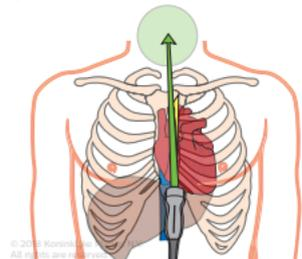

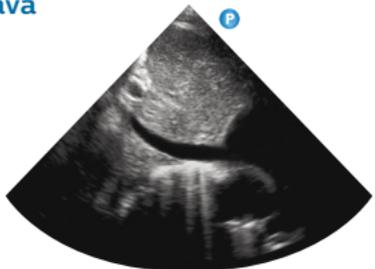

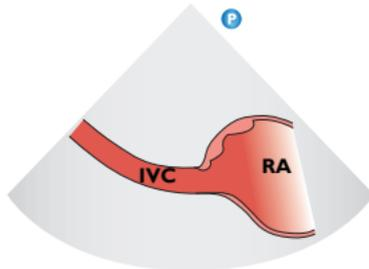

©2018 Koninklijke Philips N.V.  
All rights are reserved.

Philips reserves the right to make changes in specifications and/or to discontinue any product at any time without notice or obligation and will not be liable for any consequences resulting from the use of this publication.

ULT-18-38110 \* JAN 2018